Imaging of Coronavirus Disease 2019: A Chinese Expert Consensus Statement

Qi Yang, Qiang Liu, Haibo Xu, Hong Lu, Shiyuan Liu, Hongjun Li, on behalf of consensus statement committee from Radiology Committee on Infectious and Inflammatory Disease, Chinese Research Hospital Association, Radiology of Infection Branch, Chinese Society of Radiology, Committee on Radiology of Infection, Radiologist Branch, Chinese Medical Doctor Association



PII:	S0720-048X(20)30197-2
DOI:	https://doi.org/10.1016/j.ejrad.2020.109008
Reference:	EURR 109008
To appear in:	European Journal of Radiology
Received Date:	2 April 2020
Revised Date:	7 April 2020
Accepted Date:	8 April 2020

Please cite this article as: { doi: https://doi.org/

This is a PDF file of an article that has undergone enhancements after acceptance, such as the addition of a cover page and metadata, and formatting for readability, but it is not yet the definitive version of record. This version will undergo additional copyediting, typesetting and review before it is published in its final form, but we are providing this version to give early visibility of the article. Please note that, during the production process, errors may be discovered which could affect the content, and all legal disclaimers that apply to the journal pertain.

© 2020 Published by Elsevier.

### Imaging of Coronavirus Disease 2019: A Chinese Expert Consensus Statement

Qi Yang, MD, PhD<sup>1</sup>, Qiang Liu, MD, PhD<sup>2</sup>, Haibo Xu, MD, PhD<sup>3</sup>, Hong Lu, MD<sup>4</sup>, Shiyuan Liu, MD, PhD<sup>5</sup>, Hongjun Li, MD, PhD<sup>6</sup>, on behalf of consensus statement committee from Radiology Committee on Infectious and Inflammatory Disease, Chinese Research Hospital Association; Radiology of Infection Branch, Chinese Society of Radiology; Committee on Radiology of Infection, Radiologist Branch, Chinese Medical Doctor Association

<sup>1</sup>Department of Radiology, Beijing Chao Yang Hospital, Capital Medical University, Beijing, China, 100020

<sup>2</sup> Department of Radiology, Shandong Medical Imaging Reaserch Institute, Shandong University, Jinan, China, 250021

<sup>3</sup> Department of Radiology, Zhongnan Hospital, Wuhan University, Wuhan, China, 430071

<sup>4</sup> Department of Radiology, The Seventh People's Hospital, Chongqing, China, 400054

<sup>5</sup> Department of Radiology, Changzheng Hospital, Second Military Medical University, Shanghai, China, 200003

<sup>6</sup> Department of Radiology, Beijing You'an Hospital, Capital Medical University, Beijing, China, 100069

### **Corresponding Author:**

Hongjun Li, Beijing You'an Hospital, Capital Medical University, Beijing, China, 100069
Tel: 01083997337, Fax: 01063051182
Email: lihongjun00113@126.com
Shiyuan Liu, Changzheng Hospital, Second Military Medical University, Shanghai, China, 200003

Tel: 021-81886999, Fax: 021-63520020

Email: cjr.liushiyuan@vip.163.com

### **Consensus Statement Committee**

Hongjun Li (Beijing You'an Hospital, Capital Medical University), Shiyuan Liu (Changzheng Hospital, Second Military Medical University, Shanghai), Qi Yang (Beijing Chao Yang Hospital, Capital Medical University), Qiang Liu (Shandong Medical Imaging Reaserch Institute, Shandong University), Haibo Xu (Zhongnan Hospital, Wuhan University), Hong Lu (The Seventh People's Hospital, Chongqing), Hong Yu (Shanghai Chest Hospital, Shanghai Jiaotong University), Yali Wang (Hebei Yiling Hospital), Yibo Lu (The Forth Hospital of Nanning), Guanxun Chen (Peking University Shenzhen Hospital), Yubo Lv (Jiahui International Hospital), Xiangyu Zhu (Shandong Medical Imaging Research Institute), Zhongwei Qiao (Children's Hospital of Fudan University), Wenya Liu (Xinjiang Medical University First Hospital), Xinjiang Liu (Shanghai Pudong Hospital Fudan University Pudong Medical), Chuanjun Xu (The Second Hospital of Nanjing), Qun Lao (Hangzhou Children's Hospital), Chuanwu Jiang (Qingdao Hospital of Traditional Chinese Medicine) Li Li (Beijing YouAn Hospital, Capital Medical University), Chengxi Yan (Beijing Chaoyang Hospital, Capital Medical University), Ping Li (The Second Affiliated Hospital of Harbin Medical University), Yuling He (The First Affiliated Hospital of Nanchang University), Liva Wang (People's Hospital of Longhua, Shenzhen), Shuguang Chu (Shanghai East Hospital, Tongji University), Lina Zhang (The First Hospital of China Medical University), Xiaochun Zhang (Zhongnan Hospital of Wuhan University), Yan Zhang (Shandong Medical Imaging Research Institute), Huijuan Zhang (The South Branch of Fujian Provincial Hospital), Puxuan Lu (The Shenzhen Center for Chronic Disease Control),

Tianwu Chen (Affiliated Hospital of North Sichuan Medical College)

Highlights

- In this Chinese expert consensus statement, the pathology, clinical diagnosis, and typical imaging characteristics of COVID-19 pneumonia are reviewed.
- Chest CT plays an important role in diagnosis, in compliment with the RT-PCR test.
- COVID-19 pneumonia has different imaging features in different stages.

### Abstract

Coronavirus disease 2019 (COVID-19) is highly contagious, mainly causing inflammatory lesions in the lungs, and can also cause damage to the intestine and liver. The rapid spread of the virus that causes coronavirus disease 2019 (COVID-19) pneumonia has posed complex challenges to global public health. Early detection, isolation, diagnosis, and treatment are the most effective means of prevention and control. At present, the epidemic situation of new coronavirus infection has tended to be controlled in China, and it is still in a period of rapid rise in much of the world. The current gold standard for the diagnosis of COVID-19 is the detection of coronavirus nucleic acids, but imaging has an important role in the detection of lung lesions, stratification, evaluation of treatment strategies, and differentiation of mixed infections. This Chinese expert consensus statement summarizes the imaging features of COVID-19 pneumonia and may help radiologists across the world to understand this disease better.

### Abbreviations

COVID-19=coronavirus disease 2019 GGO=ground glass opacity RT-PCR= reverse transcription-polymerase chain reaction CT=computed tomography

Keywords: COVID-19 Pneumonia; Imaging Features; Computed Tomography

### Introduction

A series of cases of pneumonia of unknown cause was reported in Wuhan, in late December 2019<sup>[1]</sup>. Epidemiological data demonstrated person-to-person spread is the main mode of transmission, which resulted in a worldwide outbreak <sup>[2, 3]</sup>. World Health Organization (WHO) designated COVID-19 as the official name <sup>[4, 5]</sup>. The pathogen was confirmed to be severe acute respiratory syndrome coronavirus 2 (SARS-CoV-2), a betacoronavirus<sup>[5]</sup>. Standard technique to confirm COVID-19 is nucleic acid testing with reverse transcription polymerase chain reaction (RT-PCR) and/or next-gen sequencing (NGS) methods<sup>[6, 7]</sup>. Imaging features differ in different individuals and stages of the COVID-19 pneumonia, and they are also different from other infectious pulmonary diseases <sup>[8]</sup>. In order to improve the diagnosis and treatment, we first drew up the "Guideline for medical imaging in auxiliary diagnosis of coronavirus disease 2019" and participant in "Radiological diagnosis of new coronavirus infected pneumonitis: Expert recommendation from the Chinese Society of Radiology (First edition)"<sup>[9-10]</sup>. Based on these previous advices, this current overview and consensus statement is meant to inform radiologists in the rest of the world based on the Chinese experience.

### **Pathological Changes**

In post-mortem cases, the lungs show consolidation in different degrees. Serum, fibrinous exudate, and transparent membrane formation are seen in the alveolar cavity; exudation cells are mainly monocytes and macrophages, and multinucleated giant cells are easily seen. Type 2 alveolar epithelial cells proliferated significantly, and some of the cells shed. Inclusion bodies can be seen in type 2 alveolar epithelial cells and macrophages. Alveolar septal vascular congestion and edema, monocyte and lymphocyte infiltration, and intravascular thrombosis can be seen. Focal hemorrhage and necrosis of lung tissue may occur with hemorrhagic infarction. Intra-alveolar fibrosis, resulting from organization of inflammatory exudates also can be found. The epithelium of the bronchial mucosa in lungs discards, and there is formation of mucus and mucus plugs in the cavity. Coronavirus particles can be seen in the bronchial mucosal epithelium and type 2 alveolar

#### **Clinical Features**

The incubation period is  $1 \sim 14$  days, mostly 3-7 days, based on the current epidemiological evidence <sup>[13]</sup>. Fatigue, and dry cough are the most common clinical onset symptoms. Nasal congestion, sore throat, and diarrhea are atypical clinical presentations <sup>[13]</sup>. Patients with mild or moderate type only demonstrate a low fever and mild fatigue without pneumonia in the early stage of the disease <sup>[13, 14]</sup>. Most patients have a good prognosis, with few patients becoming critically ill. Prognosis is poor for the elderly and those with chronic underlying diseases, and the symptoms of children tend to be relatively mild <sup>[15, 16]</sup>. Some critically patients may have elevation of troponin level, and an increase of C-reactive protein can be seen. Critically ill patients may develop acute respiratory distress syndrome, septic shock with metabolic acidosis and coagulation dysfunction that are difficult to correct <sup>[16, 17]</sup>. For the clinical criteria, the first step is to ascertain the epidemiology history of suspected cases. Confirmed cases must be tested positive by RT-CPR assay or by NGS <sup>[18]</sup>. SARS-CoV-2 nucleic acids can be detected in nasopharyngeal swabs, sputum, or other lower respiratory tract secretions, blood, and stools <sup>[19]</sup>.

### There are four clinical types according to Chinese guideline on COVID-19 pneumonia<sup>[14]</sup>

Mild Type: Clinical symptoms are mild and no signs of pneumonia are seen on imaging.

Common Type: Fever, respiratory infections, and other symptoms; pneumonia can be seen on imaging.

Severe Type: Any of the following conditions:

- 1. Respiratory distress,  $RR \ge 30$  times/min
- 2. Resting-state oxygen saturation  $\leq 93\%$
- 3. Arterial oxygen partial pressure (PaO2)/oxygen concentration (FiO2)  $\leq$  300mmHg

Critical Type: Any of the following conditions:

- 1. Respiratory failure occurs and requires mechanical ventilation
- 2. Patient suffers from shock
- 3. Combined with other organ failure requiring ICU monitoring and treatment

#### Preparedness for the Radiology Department in the Prevention and Control of COVID-19

In Western countries, CT is not considered a screening examination for COVID- $19^{[20-22]}$ . Due to various factors such as specimen collection technology, kit quality, and the diversity of disease evolution, the false-negative rate of nucleic acid detection is relatively high in China. In the situation of suspected crowds and limited medical resources, nucleic acid test negative but CT positive (highly suggestive of viral pneumonia) are also listed as medical isolation treatment criteria in China, which is more in line with the actual situation in  $Wuhan^{[18, 9]}$ . Thus, infection prevention and control is a new task and a serious challenge facing the radiology department in China. All members must fully understand the epidemic situation and fully grasp the knowledge of infection control. The work process and working mode must be changed in accordance with the requirements. The radiology department should prepare the requirements of COVID-19 imaging examination workflows, including but not limited to: (1) set up a special waiting area and examination room for COVID-19 patients; (2) require all radiologists, technologists, and nurses to master skills of prevention of COVID-19 infection; (3) formulate emergency CT examination specifications, procedures and disinfection measures for patients with suspected COVID-19; (4) require self-protection measures for all radiologists, technologists, and nurses; (7) regulate disposal of waste protective equipment. It should be emphasized that in order to prevent cross-infection, hospitals should clearly divide the polluted area, semi-polluted area, and clean area according to the requirements of nosocomial infection control, and set up independent inspection areas.

#### **Recommendations for Chest Imaging Techniques**

Imaging, in particular chest X-ray and computed tomography (CT), is important in the detection of lung lesions, assessment of lesion size, density, and evolution. Chest X-ray examination is convenient and fast, and has been proven effective in diagnosing other coronaviruses, such as severe acute respiratory syndrome (SARS) and Middle East respiratory syndrome (MERS)<sup>[23-26]</sup>. However, the sensitivity and specificity for mild type patients are relatively low<sup>[27]</sup>. It is not recommended for patients with early COVID-19 stage. Chest CT scans can demonstrate almost all abnormalities including early mild exudative lesions. Chest CT is the most valuable imaging tool for the clinical diagnosis of early stage COVID-19 pneumonia when patients' symptoms are aspecific, especially in Wuhan with insufficient PCR tests in the early pandemic period<sup>[28, 29]</sup>. It is recommended to use volume CT with a maximum acquisition slice thickness of 5 mm ( $\geq$ 16 slice multi-detector CT) and a reconstruction slice thickness of 1.0 to 1.5 mm<sup>[30]</sup>. Multi-planar reformats (transverse, sagittal,

and coronal planes) are beneficial for the early detection of lesions in patients with negative nucleic acid tests<sup>[9]</sup>.

### **Typical Features on Chest X-Ray**

Multiple small patchy shadows and interstitial changes in the lower zone of lungs are typical imaging features in common type patients <sup>[9]</sup>. With the progression of the disease, it may manifest as a patchy distribution or multiple consolidations<sup>[13, 27, 31]</sup>. In severe and critical type COVID-19 pneumonia, multifocal or diffuse consolidation can be seen in both lungs, showing as "white lung"<sup>[16]</sup>. Chest X-ray is only suitable for primary hospitals without examination conditions and follow-up of critically ill patients.

#### **Typical Features on Chest CT**

Typical features on chest CT include ground-glass opacity with a cloud-like change on chest CT, not obscuring the accompanying pulmonary vascular structures in lungs<sup>[32, 33]</sup>. Corresponding pathological changes are exudation in the alveolar cavity with partial filling of the air cavity, mainly from serous and fibrinous exudates, alveolar septal vascular congestion and edema. Disease progression mostly occurs in a course of 7-10 days, with enlarged and increased density of GGO, and consolidated lesions with air bronchogram sign <sup>[9, 34, 35]</sup>. GGOs from the early stage expand, and the density increases gradually. Consolidation shows increased lung parenchymal density, and blurred borders of the pulmonary blood vessels and airway walls due to the loss of air contrast. The lesion range can be acinar, leaflet, lung segment or lung lobe. Lesions are distributed as bilateral asymmetrical subpleural wedge-shaped or fan-shaped, mostly in the caudal regions of the lung and dorsal subpleural area <sup>[36]</sup>. When interlobular septa and intralobular interstitium are thickened, this is displayed as subpleural reticulation according to a "crazy paving" pattern <sup>[38-40]</sup>. The underlying pathological changes are pulmonary edema, protein exudation, thickening of intralobular interstitial, and multinucleated giant cells and macrophage infiltration in the alveolar cavity<sup>[37]</sup>. Critical stage disease may show further expansion of consolidations, with the whole lung showing increased opacity, a socalled "white lung"<sup>[9, 35]</sup>. In recovery stage patients, the lesion area is reduced and absorbed, or only residual fibrous lesions are seen<sup>[38]</sup>. Less common findings include pleural effusion, stretch bronchiectasis, and thoracic lymphadenopathy (Imaging examples are shown in Figures 1-5).

#### **Dynamic Changes on Chest CT**

Chest CT can also evaluate the time course of COVID-19 and assess the evolution of disease severity. Chung et al<sup>[34]</sup> evaluated each of the five lung lobes and determined the degree of involvement and rated the severity of each lobe. The patients who had the highest score (of 19) were admitted to the intensive care unit with multiple bilateral GGOs and subsegmental consolidation. Pan et al<sup>[28]</sup> investigated the time course of lung changes during recovery from COVID-19 pneumonia. The results showed that with the evolution of the disease, GGO would enlarge with a crazy paving pattern and partial consolidation. Lung involvement reached a maximum at about the 10th day after the onset, and the crazy-paving pattern was resolved entirely in the absorption stage about the 14th day after the disease onset, which means that the crazy-paving pattern may become an important indicator for evaluation of disease evolution. Other studies focusing on the evolution of COVID-19 pneumonia concluded that the lung segments showed marked changes with decreasing of GGOs and increasing of crazy-paving pattern and consolidation <sup>[9, 39-42]</sup>. Patients recovering from COVID-19 can be tracked with CT to assess for long-term or permanent lung damage, including fibrosis. (Imaging examples are shown in Figures 6-7).

### Differential diagnosis with other Pneumonia

Although the imaging features of COVID-19 overlap with those of SARS and MERS, there are differences on imaging exams that set the COVID-19 pneumonia apart. It is essential to make a differential diagnosis for early identification of borderline patients and determination of the appropriate treatment. Viral pneumonia is characterized by alveolar wall edema and interstitial changes<sup>[43]</sup>. Streptococcus pneumonia is characterized by the consolidation of lobes or lobules without GGO<sup>[44]</sup>. Both mycoplasma and aspiration pneumonia distribute along the bronchovascular bundle<sup>[45-47]</sup>, which is significantly different from COVID-19 pneumonia. In a study comparing chest CT from 219 patients with COVID-19 pneumonia in China and 205 patients with other causes of viral pneumonia in the United States, COVID-19 pneumonia cases were more likely to have a peripheral distribution (80 versus 57 percent), and GGO (91 versus 68 percent)<sup>[8]</sup>. COVID-19 patients more frequently had multifocal involvement on CT, compared with unifocal

involvement in SARS and MERS <sup>[24, 26, 48]</sup>. Table 1 shows the differential diagnosis between COVID-19 pneumonia and other respiratory disease.

### Application of Artificial intelligence (AI) in COVID-19

A large amount of CT images makes it difficult for radiologists to compare among serial studies. Thus, rapid detection, accurate location of lesions, and evaluation of lesion size, properties, and lesion dynamics are urgent issues that need to be addressed. An AI-assisted diagnostic system for COVID-19 has been developed in China. It takes about 15 seconds with an accuracy rate above 90%<sup>[49]</sup>. The AI-system has outstanding performance in the detection of subtle GGO, which is the most easily missed typical CT feature of COVID-19. Also, it can precisely segment the lesion region, calculate the lesion volume, volume rates of lesions to total/left/right lung, and each lung lobe. Comparing CT scans of the same patient at several time points, the radiologist can use the system to measure changes in each lesion and track the progression of the disease (Figure 8). Some researchers have tried to apply AI in CT image analysis to differentiate COVID-19 from other viral pneumonia patients<sup>[50]</sup>. With clinical symptoms, laboratory testing results, and contact or travel history, the AI system can help doctors identify patients with risk of progressing to a more severe disease state at the time of admission, for timely, precise, and effective treatment decisions. Hence, precise lesion labeling, segmentation, and quantification analysis of COVID-19 lesions is the future of AI.

#### Conclusion

In general, combined chest CT, clinical symptoms, and laboratory tests facilitates the diagnosis of COVID-19. Increasing in-depth understanding of the disease, research, and the continuous improvement of AI technology will further promote the establishment of a comprehensive prevention and control system of early screening, diagnosis, isolation, and treatment of COVID-19 pneumonia.

### **Competing interests**

The authors declare that they have no competing interests.

Funding: This work was supported by National Science Foundation of China (No. 62041601).

#### Reference

[1] WHO, Clinical management of severe acute respiratory infection when novel coronavirus (nCoV)

infection is suspected (2020). https://www.healthynewbornnetwork.org/resource/clinicalmanagement-of-severe-acute-respiratory-infection-when-novel-coronavirus-2019-ncov infectionis-suspected

[2] C. Rothe, M. Schunk, P. Sothmann, G. Bretzel, G. Froeschl, C. Wallrauch, T. Zimmer, V. Thiel, C. Janke, W. Guggemos, M. Seilmaier, C. Drosten, P. Vollmar, K. Zwirglmaier, S. Zange, R. Wolfel, M. Hoelscher, Transmission of 2019-nCoV Infection from an Asymptomatic Contact in Germany, N Engl J Med. 382 (2020) 970-971. https://doi.org/10.1056/NEJMc2001468

[3] Q. Li, X. Guan, P. Wu, X. Wang, L. Zhou, Y. Tong, R. Ren, K.S.M. Leung, E.H.Y. Lau, J.Y. Wong, X. Xing, N. Xiang, Y. Wu, C. Li, Q. Chen, D. Li, T. Liu, J. Zhao, M. Li, W. Tu, C. Chen, L. Jin, R. Yang, Q. Wang, S. Zhou, R. Wang, H. Liu, Y. Luo, Y. Liu, G. Shao, H. Li, Z. Tao, Y. Yang, Z. Deng, B. Liu, Z. Ma, Y. Zhang, G. Shi, T.T.Y. Lam, J.T.K. Wu, G.F. Gao, B.J. Cowling, B. Yang, G.M. Leung, Z. Feng, Early Transmission Dynamics in Wuhan, China, of Novel Coronavirus-Infected Pneumonia, N Engl J Med. (2020). https://doi.org/10.1056/NEJMoa2001316

[4] World Health Organization. Statement on the second meeting of the International Health Regulations (2005) Emergency Committee regarding the outbreak of novel coronavirus (2019-nCoV). https://www.who.int/news-room/detail/30-01-2020-statement-onthe-second-meeting-of-the-international-health-regulations-(2005)-emergencycommittee-regarding-the-outbreak-of-novel-coronavirus-(2019-ncov).

[5] A.E. Gorbalenya, S.C. Baker, R.S. Baric, R.J. de Groot, C. Drosten, A.A. Gulyaeva, B.L. Haagmans, C. Lauber, A.M. Leontovich, B.W. Neuman, D. Penzar, S. Perlman, L.L.M. Poon, D.V. Samborskiy, I.A. Sidorov, I. Sola, J. Ziebuhr, V. Coronaviridae Study Group of the International Committee on Taxonomy of, The species Severe acute respiratory syndrome-related coronavirus: classifying 2019-nCoV and naming it SARS-CoV-2, Nature Microbiology. (2020). https://doi.org/10.1038/s41564-020-0695-z

[6] V.M. Corman, O. Landt, M. Kaiser, R. Molenkamp, A. Meijer, D.K.W. Chu, T. Bleicker, S. Brünink, J. Schneider, M.L. Schmidt, D. Mulders, B.L. Haagmans, B. van der Veer, S. van den

Brink, L. Wijsman, G. Goderski, J.L. Romette, J. Ellis, M. Zambon, M. Peiris, H. Goossens, C. Reusken, M.P.G. Koopmans, C. Drosten, Detection of 2019 novel coronavirus (2019-nCoV) by real-time RT-PCR, Euro Surveill. 25 (2020). https://doi.org/10.2807/1560-7917.Es.2020.25.3.2000045

[7] L.B. Reller, M.P. Weinstein, D.R. Murdoch, Nucleic Acid Amplification Tests for the Diagnosis of Pneumonia, Clinical Infectious Diseases. 36 (2003) 1162-1170. https://doi.org/10.1086/374559

[8] H.X. Bai, B. Hsieh, Z. Xiong, K. Halsey, J.W. Choi, T.M.L. Tran, I. Pan, L.-B. Shi, D.-C. Wang, J. Mei, X.-L. Jiang, Q.-H. Zeng, T.K. Egglin, P.-F. Hu, S. Agarwal, F. Xie, S. Li, T. Healey, M.K. Atalay, W.-H. Liao, Performance of radiologists in differentiating COVID-19 from viral pneumonia on chest CT, Radiology. 0 200823. https://doi.org/10.1148/radiol.2020200823

[9] Chinese Society of Radiology. Radiological diagnosis of new coronavirus infected pneumonitis: Expert recommendation from the Chinese Society of Radiology (First edition). Chin J Radiol, ,54(2020): E001-E001. https://doi.org/ 10.3760/cma.j.issn.1005-1201.2020.0001.

[10] Radiology of Infection Sub-branch, Radiology Branch, Chinese Medical Association. Guideline for medical imaging in auxiliary diagnosis of coronavirus disease 2019. Chin J Med Imaging Technol,2020 (36) 321-331. https://doi.org/10.13929/j.issn.1003-3289.2020.03.001

[11] Z. Xu, L. Shi, Y. Wang, J. Zhang, L. Huang, C. Zhang, S. Liu, P. Zhao, H. Liu, L. Zhu, Y. Tai, C. Bai, T. Gao, J. Song, P. Xia, J. Dong, J. Zhao, F.-S. Wang, Pathological findings of COVID-19 associated with acute respiratory distress syndrome, The Lancet Respiratory Medicine. (2020). https://doi.org/10.1016/s2213-2600(20)30076-x

[12] T. Zhang, L.X. Sun, R.E. Feng, Comparison of clinical and pathological features between severe acute respiratory syndrome and coronavirus disease 2019, Zhonghua Jie He He Hu Xi Za Zhi. 43 (2020) E040. https://doi.org/10.3760/cma.j.cn112147-20200311-00312

[13] W.j. Guan, Z.-y. Ni, Y. Hu, W.-h. Liang, C.-q. Ou, J.-x. He, L. Liu, H. Shan, C.-l. Lei, D.S.C. Hui, B. Du, L.-j. Li, G. Zeng, K.-Y. Yuen, R.-c. Chen, C.-l. Tang, T. Wang, P.-y. Chen, J. Xiang, S.-y. Li, J.-l. Wang, Z.-j. Liang, Y.-x. Peng, L. Wei, Y. Liu, Y.-h. Hu, P. Peng, J.-m. Wang, J.-y. Liu, Z. Chen, G. Li, Z.-j. Zheng, S.-q. Qiu, J. Luo, C.-j.Ye, S.-y. Zhu, N.-s. Zhong, Clinical Characteristics of Coronavirus Disease 2019 in China, New England Journal of Medicine. (2020). https://doi.org/10.1056/NEJMoa2002032

[14] General Office of National Health Committee. Office of state administration of traditional Chinese medicine. Notice on the issuance of a programme for the diagnosis and treatment of novel coronavirus (2019-nCoV) infected pneumonia (trial seventh edition). http://bgs.satcm.gov.cn/zhengcewenjian/2020-02-06/12847.html

[15] C. Huang, Y. Wang, X. Li, L. Ren, J. Zhao, Y. Hu, L. Zhang, G. Fan, J. Xu, X. Gu, Z. Cheng, T. Yu, J. Xia, Y. Wei, W. Wu, X. Xie, W. Yin, H. Li, M. Liu, Y. Xiao, H. Gao, L. Guo, J. Xie, G. Wang, R. Jiang, Z. Gao, Q. Jin, J. Wang, B. Cao, Clinical features of patients infected with 2019 novel coronavirus in Wuhan, China, Lancet. 395 (2020) 497-506. https://doi.org/10.1016/s0140-6736(20)30183-5

[16] X. Yang, Y. Yu, J. Xu, H. Shu, J.a. Xia, H. Liu, Y. Wu, L. Zhang, Z. Yu, M. Fang, T. Yu, Y. Wang, S. Pan, X. Zou, S. Yuan, Y. Shang, Clinical course and outcomes of critically ill patients with SARS-CoV-2 pneumonia in Wuhan, China: a single-centered, retrospective, observational study, The Lancet Respiratory Medicine. (2020). https://doi.org/10.1016/s2213-2600(20)30079-5
[17] F. Zhou, T. Yu, R. Du, G. Fan, Y. Liu, Z. Liu, J. Xiang, Y. Wang, B. Song, X. Gu, L. Guan, Y. Wei, H. Li, X. Wu, J. Xu, S. Tu, Y. Zhang, H. Chen, B. Cao, Clinical course and risk factors for mortality of adult inpatients with COVID-19 in Wuhan, China: a

retrospective cohort study, The Lancet. 395 (2020) 1054-1062. https://doi.org/10.1016/s0140-6736(20)30566-3

[18] General Office of National Health Committee. Office of state administration of traditional Chinese medicine. Notice on the issuance of a programme for the diagnosis and treatment of novel coronavirus (2019-nCoV) infected pneumonia (trial fifth edition). http://bgs.satcm.gov.cn/zhengcewenjian/2020-02-06/12847.html

[19] J.F. Chan, C.C. Yip, K.K. To, T.H. Tang, S.C. Wong, K.H. Leung, A.Y. Fung, A.C. Ng, Z. Zou, H.W. Tsoi, G.K. Choi, A.R. Tam, V.C. Cheng, K.H. Chan, O.T. Tsang, K.Y. Yuen, Improved molecular diagnosis of COVID-19 by the novel, highly sensitive and specific COVID-19-RdRp/Hel real-time reverse transcription-polymerase chain reaction assay validated in vitro and with clinical specimens, J. Clin. Microbiol. (2020). https://doi.org/10.1128/JCM.00310-20

[20] M. Mossa-Basha, C.C. Meltzer, D.C. Kim, M.J. Tuite, K.P. Kolli, B.S. Tan, Radiology Department Preparedness for COVID-19: Radiology Scientific Expert Panel, Radiology. 0 200988. https://doi.org/10.1148/radiol.2020200988

[21] S. Simpson, F.U. Kay, S. Abbara, S. Bhalla, J.H. Chung, M. Chung, T.S. Henry, J.P. Kanne, S. Kligerman, J.P. Ko, H. Litt, Radiological Society of North America Expert Consensus Statement on Reporting Chest CT Findings Related to COVID-19. Endorsed by the Society of Thoracic Radiology, the American College of Radiology, and RSNA, Radiology: Cardiothoracic Imaging. 2 (2020) e200152. https://doi.org/10.1148/ryct.2020200152

[22] British Society of Thoracic Imaging, Thoracic Imaging in COVID-19 Infection: Guidance for the Reporting Radiologist (Second edition). https://www.bsti.org.uk/standards-clinicalguidelines/clinical-guidelines/bsti-covid-19-guidance-for-the-reporting-radiologist/

[23] T.J. Franks, P.Y. Chong, P. Chui, J.R. Galvin, R.M. Lourens, A.H. Reid, E. Selbs, C.P. McEvoy, C.D. Hayden, J. Fukuoka, J.K. Taubenberger, W.D. Travis, Lung pathology of severe acute respiratory syndrome (SARS): a study of 8 autopsy cases from Singapore, Hum Pathol. 34 (2003) 743-8. https://doi.org/10.1016/s0046-8177(03)00367-8

[24] G.J. Kaw, D.Y. Tan, Y.S. Leo, I.Y. Tsou, G. Wansaicheong, T.S. Chee, Chest radiographic findings of a case of severe acute respiratory syndrome (SARS) in Singapore, Singapore Med. J. 44 (2003) 201-4.

[25] I.Y. Tsou, L.E. Loh, G.J. Kaw, I. Chan, T.S. Chee, Severe acute respiratory syndrome (SARS) in a paediatric cluster in Singapore, Pediatr. Radiol. 34 (2004) 43-6. https://doi.org/10.1007/s00247-003-1042-2

[26] A.E. Ahmed, H. Al-Jahdali, A.N. Alshukairi, M. Alaqeel, S.S. Siddiq, H. Alsaab, E.A. Sakr, H.A. Alyahya, M.M. Alandonisi, A.T. Subedar, N.M. Aloudah, S. Baharoon, M.A. Alsalamah, S. Al Johani, M.G. Alghamdi, Early identification of pneumonia patients at increased risk of Middle East respiratory syndrome coronavirus infection in Saudi Arabia, Int J Infect Dis. 70 (2018) 51-56. https://doi.org/10.1016/j.ijid.2018.03.005

[27] W.J. Guan, Z.Y. Ni, Y. Hu, W.H. Liang, C.Q. Ou, J.X. He, L. Liu, H. Shan, C.L. Lei, D.S.C. Hui, B. Du, L.J. Li, G. Zeng, K.Y. Yuen, R.C. Chen, C.L. Tang, T. Wang, P.Y. Chen, J. Xiang, S.Y. Li, J.L. Wang, Z.J. Liang, Y.X. Peng, L. Wei, Y. Liu, Y.H. Hu, P. Peng, J.M. Wang, J.Y. Liu, Z. Chen, G. Li, Z.J. Zheng, S.Q. Qiu, J. Luo, C.J. Ye, S.Y. Zhu, N.S. Zhong, Clinical Characteristics of Coronavirus Disease 2019 in China, N Engl J Med. (2020). https://doi.org/10.1056/NEJMoa2002032

[28] Y. Pan, H. Guan, S. Zhou, Y. Wang, Q. Li, T. Zhu, Q. Hu, L. Xia, Initial CT findings and temporal changes in patients with the novel coronavirus pneumonia (2019-nCoV): a study of 63 patients in Wuhan, China, Eur Radiol. (2020). https://doi.org/10.1007/s00330-020-06731-x

[29] Y. Xiong, D. Sun, Y. Liu, Y. Fan, L. Zhao, X. Li, W. Zhu, Clinical and High-Resolution CT Features of the COVID-19 Infection: Comparison of the Initial and Follow-up Changes, Investigative Radiology. (2020). https://doi.org/10.1007/s00330-020-06731-x.

[30] T.M.F. Xiao-yuan, Expert Consensus on Imaging Diagnosis and Infection Control for COVID-19, Chin Comput Med Imag. 26. https://doi.org/10.19627/j.cnki.cn31-1700/th.20200309.001

[31] X.W. Xu, X.X. Wu, X.G. Jiang, K.J. Xu, L.J. Ying, C.L. Ma, S.B. Li, H.Y. Wang, S. Zhang, H.N. Gao, J.F. Sheng, H.L. Cai, Y.Q. Qiu, L.J. Li, Clinical findings in a group of patients infected with the 2019 novel coronavirus (SARS-Cov-2) outside of Wuhan,

China: retrospective case series, BMJ. 368 (2020) m606. https://doi.org/10.1136/bmj.m606

[32] W.R. Webb, Thin-Section CT of the Secondary Pulmonary Lobule: Anatomy and the Image—
The 2004 Fleischner Lecture, Radiology. 239 (2006) 322-338.
https://doi.org/10.1148/radiol.2392041968

[33] H.J. Koo, S. Lim, J. Choe, S.H. Choi, H. Sung, K.H. Do, Radiographic and CT Features of Viral Pneumonia, Radiographics. 38 (2018) 719-739. https://doi.org/10.1148/rg.2018170048

[34] M. Chung, A. Bernheim, X. Mei, N. Zhang, M. Huang, X. Zeng, J. Cui, W. Xu, Y.

Yang, Z.A. Fayad, A. Jacobi, K. Li, S. Li, H. Shan , CT Imaging Features of 2019NovelCoronavirus(2019-nCoV),Radiology.(2020)200230.https://doi.org/10.1148/radiol.2020200230

[35] W. Kong, P.P. Agarwal, Chest imaging appearance of COVID-19 infection, Radiology: Cardiothoracic Imaging. 2 (2020) e200028. https://doi.org/10.1148/ryct.2020200028

[36] J. Lei, J. Li, X. Li, X. Qi, CT Imaging of the 2019 Novel Coronavirus (2019-nCoV) Pneumonia, Radiology. (2020) 200236. https://doi.org/10.1148/radiol.2020200236

[37] T. Franquet, Imaging of pulmonary viral pneumonia, Radiology. 260 (2011) 18-39. https://doi.org/10.1148/radiol.11092149

[38] Y.N. Duan, J. Qin, Pre- and Posttreatment Chest CT Findings: 2019 Novel

Coronavirus (2019-nCoV) Pneumonia, Radiology. (2020) 200323. https://doi.org/10.1148/radiol.2020200323

[39] S.H. Yoon, K.H. Lee, J.Y. Kim, Y.K. Lee, H. Ko, K.H. Kim, C.M. Park, Y.H. Kim, Chest Radiographic and CT Findings of the 2019 Novel Coronavirus Disease (COVID-19): Analysis of Nine Patients Treated in Korea, Korean J Radiol. (2020). https://doi.org/10.3348/kjr.2020.0132
[40] H. Shi, X. Han, C. Zheng, Evolution of CT Manifestations in a Patient Recovered from 2019 Novel Coronavirus (2019-nCoV) Pneumonia in Wuhan, China, Radiology. (2020) 200269. https://doi.org/10.1148/radiol.2020200269

[41] F. Song, N. Shi, F. Shan, Z. Zhang, J. Shen, H. Lu, Y. Ling, Y. Jiang, Y. Shi, Emerging 2019
Novel Coronavirus (2019-nCoV) Pneumonia, Radiology. (2020) 200274.
https://doi.org/10.1148/radiol.2020200274

[42] M.-Y. Ng, E.Y. Lee, J. Yang, F. Yang, X. Li, H. Wang, M.M.-s. Lui, C.S.-Y. Lo, B. Leung, P.-L. Khong, Imaging profile of the COVID-19 infection: radiologic findings and literature review, Radiology: Cardiothoracic Imaging. 2 (2020) e200034. https://doi.org/10.1148/ryct.2020200034
[43] N.S. Paul, H. Roberts, J. Butany, T. Chung, W. Gold, S. Mehta, E. Konen, A. Rao, Y. Provost, H.H. Hong, L. Zelovitsky, G.L. Weisbrod, Radiologic Pattern of Disease in Patients with Severe Acute Respiratory Syndrome: The Toronto Experience, RadioGraphics. 24 (2004) 553-563. https://doi.org/10.1148/rg.242035193

[44] F. Okada, Y. Ando, S. Matsushita, R. Ishii, T. Nakayama, K. Morikawa, A. Ono, T. Maeda,
H. Mori, Thin-section CT findings of patients with acute Streptococcus pneumoniae pneumonia with and without concurrent infection, The British journal of radiology. 85 (2012) e357-e364. https://doi.org/10.1259/bjr/18544730

[45] S. Kashyap, M. Sarkar, Mycoplasma pneumonia: Clinical features and management, LungIndia. 27 (2010) 75-85. https://doi.org/10.4103/0970-2113.63611

[46] W.-L. Guo, J. Wang, L.-Y. Zhu, C.-L. Hao, Differentiation between mycoplasma and viral community-acquired pneumonia in children with lobe or multi foci infiltration: a retrospective case study, BMJ open. 5 (2015) e006766-e006766. https://doi.org/10.1136/bmjopen-2014-006766

[47] J.S. Lee, G. Gong, T.H. Lim, Squalene Aspiration Pneumonia: Thin-Section CT and Histopathologic Findings, Journal of the Korean Radiological Society. 38.

[48] A.M. Ajlan, R.A. Ahyad, L.G. Jamjoom, A. Alharthy, T.A. Madani, Middle East Respiratory Syndrome Coronavirus (MERS-CoV) Infection: Chest CT Findings,

American Journal of Roentgenology. 203 (2014) 782-787. https://doi.org/10.2214/AJR.14.13021 [49] Elise Mak, China uses AI in medical imaging to speed up COVID-19 diagnosis. https://www.bioworld.com/articles/433530-china-uses-ai-in-medical-imaging-to-speed-up-covid-19-diagnosis

[50] G. Chassagnon, M. Vakalopoulou, N. Paragios, M.P. Revel, Artificial intelligence applications for thoracic imaging, Eur J Radiol. 123 (2020) 108774. https://doi.org/10.1016/j.ejrad.2019.108774

### **Figures and Figure Caption**

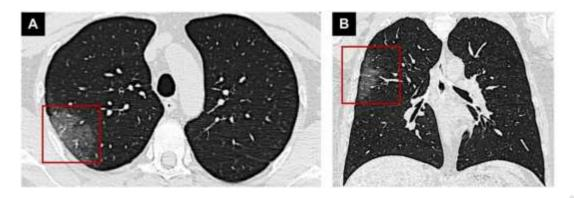

**Figure 1. CT findings of early-stage COVID-19.** A 36-year-old male with a history of close contact with comfirmed cases. Fever had been present for six days. Chest CT shows a unilateral pure GGO lesion (red rectangles) in the posterior segment of the right upper lobe on axial (A) and coronal view (B).

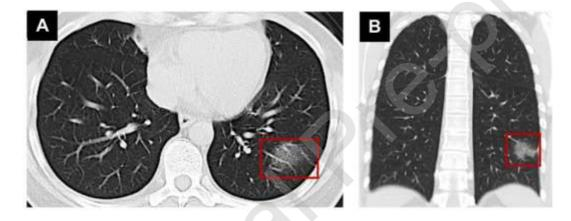

**Figure 2. CT findings of early-stage COVID-19.** A 43-year-old male with a history of travel to Wuhan presented with fever for 6 days. Axial (A) and coronal view (B) of chest CT shows a peripheral, unilateral GGO lesion in the posterobasal segment of the left lower lobe (red rectangles).

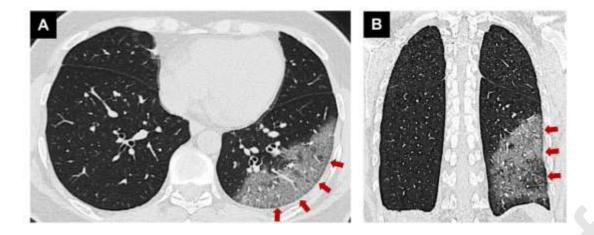

**Figure 3. CT findings of COVID-19 in progressive stage.** Diffuse GGO lesions associated with smooth interlobular and intralobular septal thickening (red arrows) are seen in the posterobasal segment of the left lower lobe in both axial (A) and coronal planes (B).

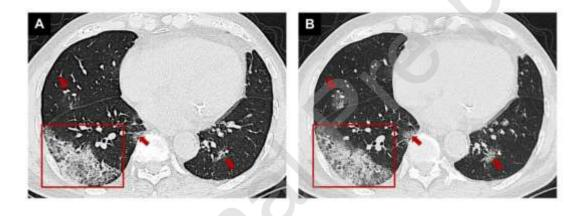

**Figure 4. CT findings of COVID-19 in progressive stage.** A 78-year-old male with a history of contact with COVID-19 patients. A crazy-paving pattern (A, red rectangle) across the subpleural area of the posterolateral segment of right lower lobe and multiple ill-defined GGOs (A, red arrows) in bilateral lungs can be seen. Repeat CT performed 4 days after admission shows that most of the lesions had improved (B, red rectangle and arrows) with an increased intensity in both lungs.

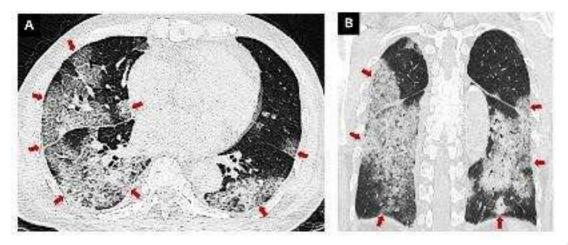

**Figure 5. CT findings in critically ill COVID-19 patient.** A 35-year-old male with severe COVID-19. The axial (A) and coronal view (B) of unenhanced chest CT images show diffuse GGO with multiple consolidations in both lungs, giving the white lung appearance as indicated by red arrows.

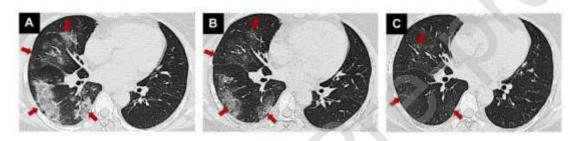

**Figure 6. Temporal lung changes of a 56-year-old female with COVID-19.** After three days of fever, lung findings on coronal non-contrast chest CT were multiple consolidations and patchy GGOs located in the subpleural area in the middle and lower lobes of the right lung (A, red arrows). Follow-up chest CT images obtained after one

(B) and two (C) weeks show absorption of lesions (red arrows) with a gradual decrease in extent and density.

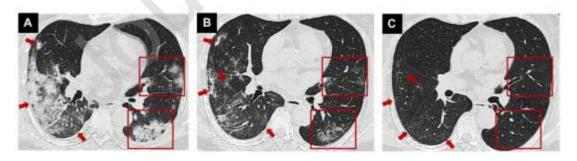

**Figure 7. CT findings during the absorption period of COVID-19.** A 68-year-old female presented with fever for six days. Lung findings on chest CT were patchy GGO and mass

consolidation in both lungs (A, red rectangles and arrows). Lung lesions gradually absorbed on the CT five days later (B, red rectangles and arrows). After ten days, a few ill-defined GGOs remained in both lungs (C, red rectangles and arrows).

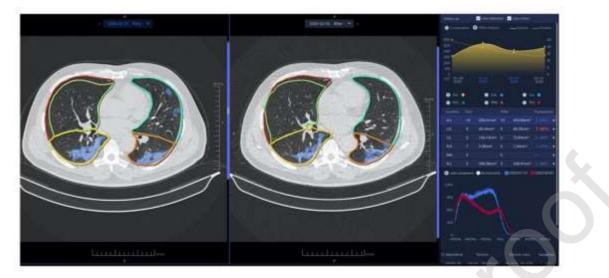

**Figure 8.** The web client of an AI assisted COVID-19 diagnosis system. The lesion contours are labeled on the axial images of chest CT. In the follow-up module, the previous CT and subsequent CT images are on the left and right sides, along with a quantitative comparative analysis of the two CT lesions on the right information bar.

### Table 1

### Differential Diagnosis between COVID-19 pneumonia and other Respiratory Disease

Diseases	CT findings
	Bilateral diffuse GGO, confluent rapidly
	Thickened bronchovascular bundle
Influenza A virus pneumoni	<b>a</b> With or without consilidation
	Distributed along with the bronchial vascular bundle or subpleural region
Streptococcus pneumoniae	Consolidation of lobes or lobules without GGO
Mycoplasma pneumonia	Bronchial wall Thickening
	Patchy shadows along the bronchovascular bundle
	Accompany with CT signs like tree-in-budThe tree-in-bud sign
Aspiration pneumonia	Bronchiectasis
	Multifocal GGO
	GGO change quickly and be absorbed in a short time
SARS	Unilateral or bilateral GGO, partially consolidate
	Inter and intra lobular septal thickening and crazy-paving sign could be found
	Bilateral, basliar subpleural airspace
MERS	Diffuse GGO
	Lobular septal thickening and pleural effusions are atypical
COVID-19	Multifocal GGO associated with air bronchogram and/or crazy- paving pattern
	The lesions can be segmental or lobular distribution, partially confluent
	Located in Subpleural
	Wedge-shaped or fanlike
	perpendicular to the bronchovascular bundle